*Pariétal*



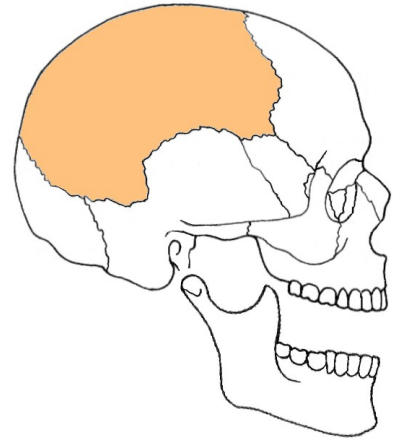

*Pariétal*



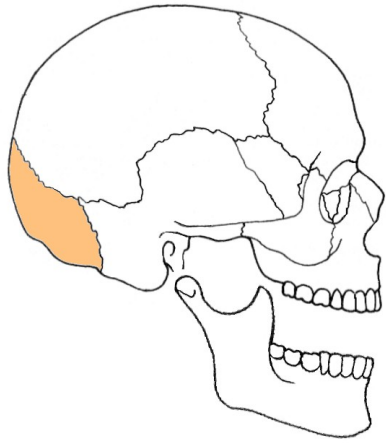

*Occipital*



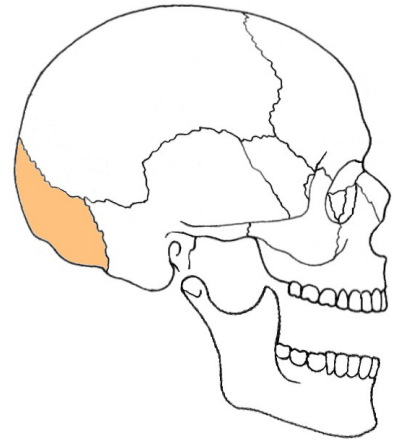

*Occipital*



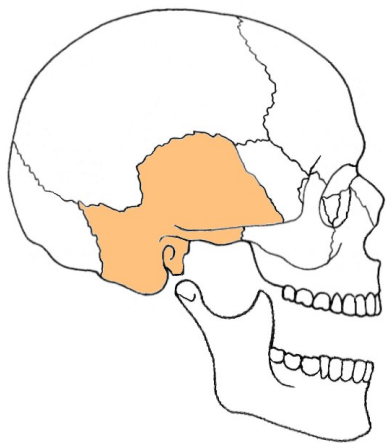

*Temporal*



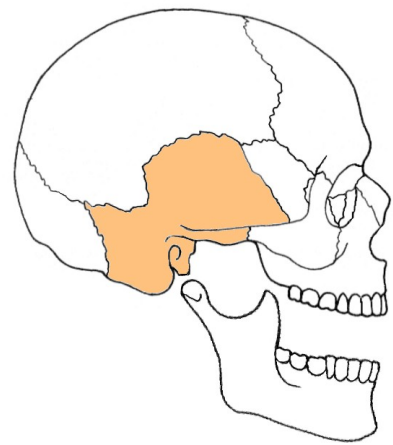

*Temporal*



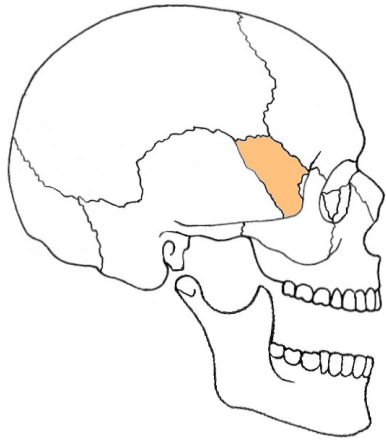

*Sphénoïde*



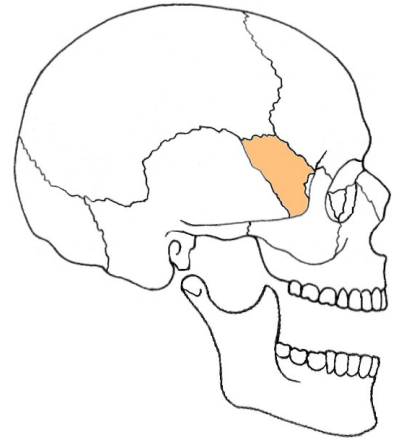

*Sphénoïde*



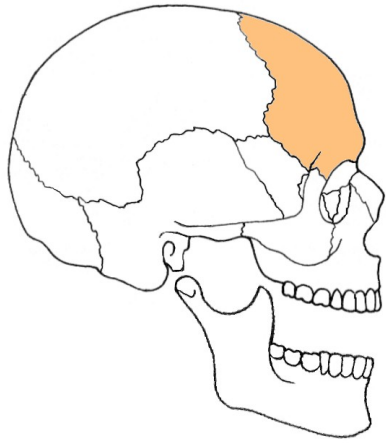

*Frontal*



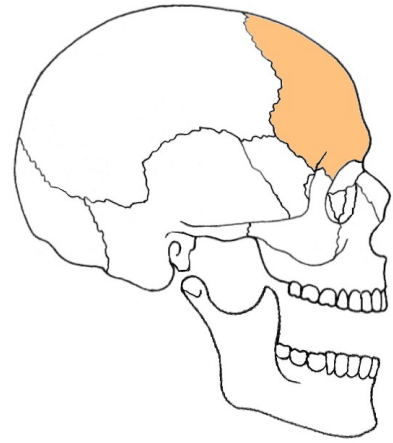

*Frontal*



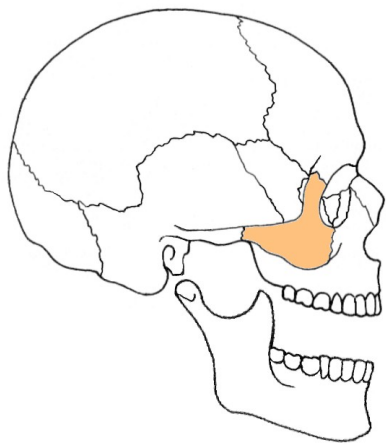

*Zygomatique*



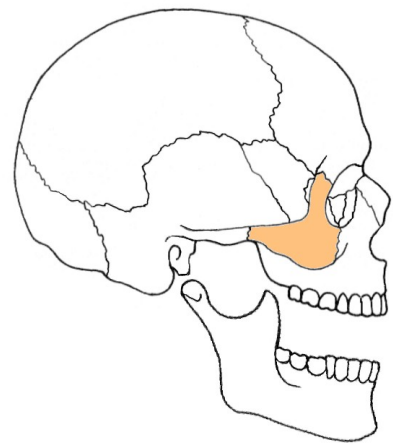

*Zygomatique*



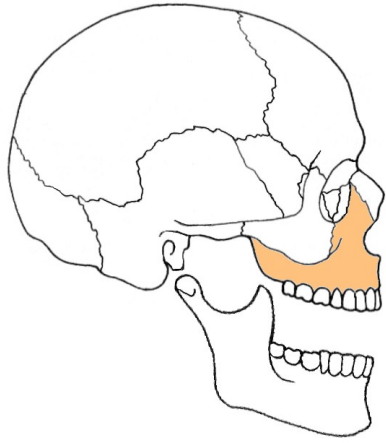

*Maxillaire*



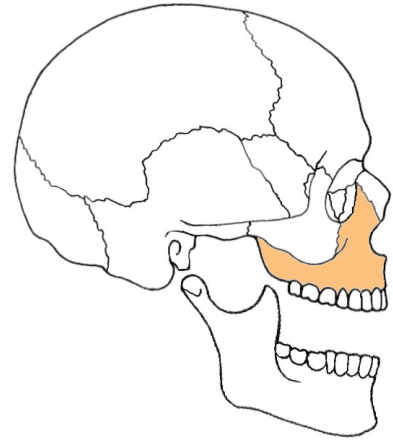

*Maxillaire*



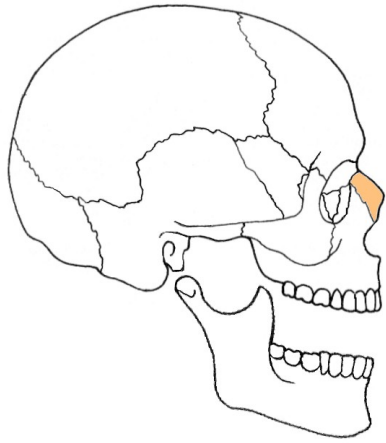

*Nasal*



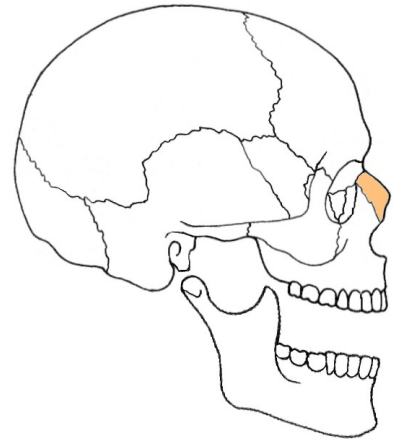

*Nasal*



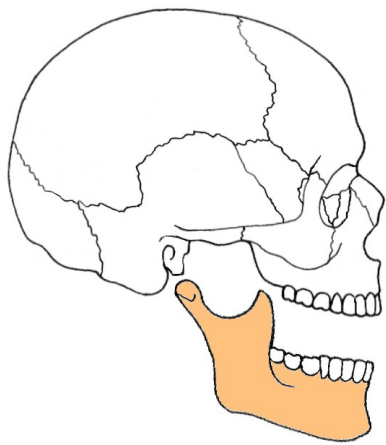

*Mandibule*



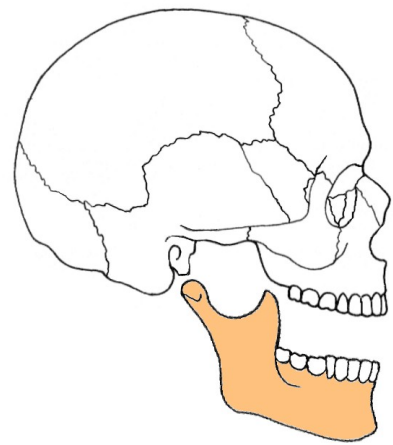

*Mandibule*



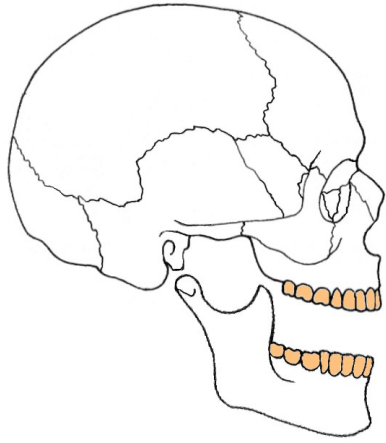

*Dents*



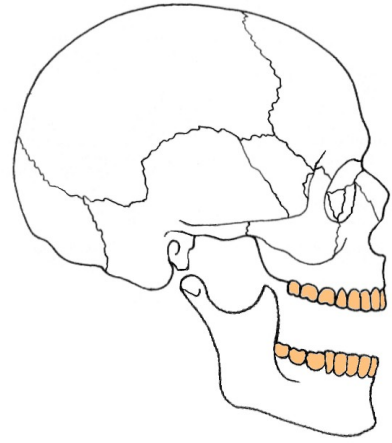

*Dents*



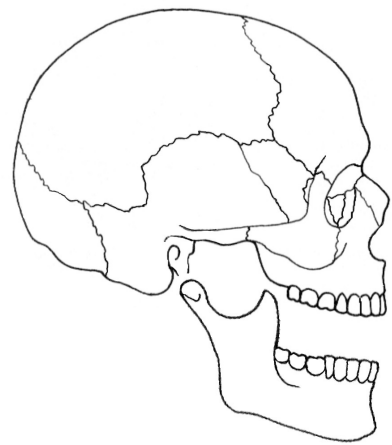

*Les os du crâne*